

A grayscale, close-up photograph of a woman's face, showing her eyes, nose, and lips. Her hair is dark and styled. The image is positioned on the left side of the slide.

Pigmented Lesions

BEFORE & AFTER ELLIPSE TREATMENT

CLINICALLY PROVEN

SAFE AND EFFECTIVE

Pigmented Lesions

Café au lait macules



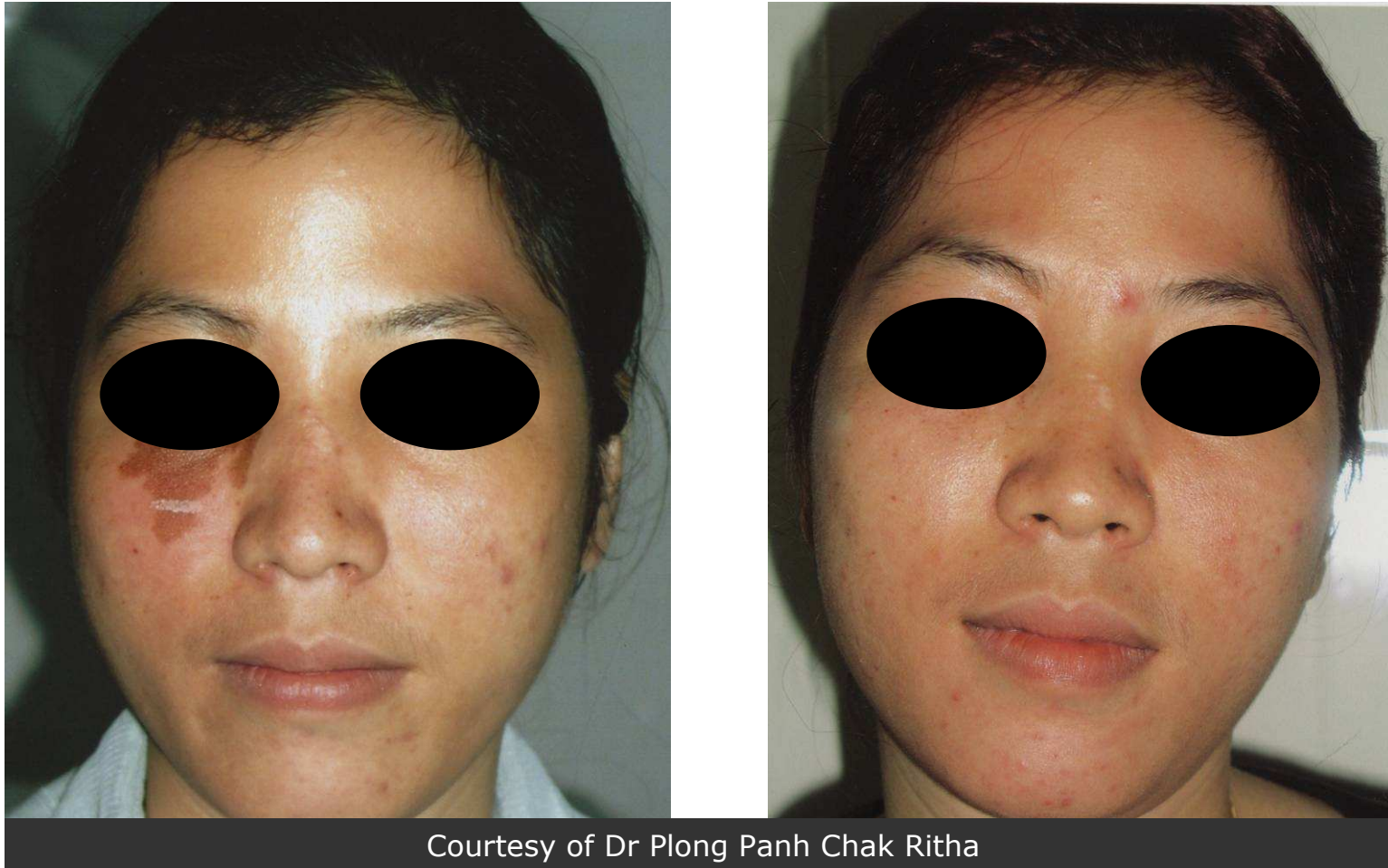

Before and after 2 treatments

Pigmented Lesions



Solar lentigines



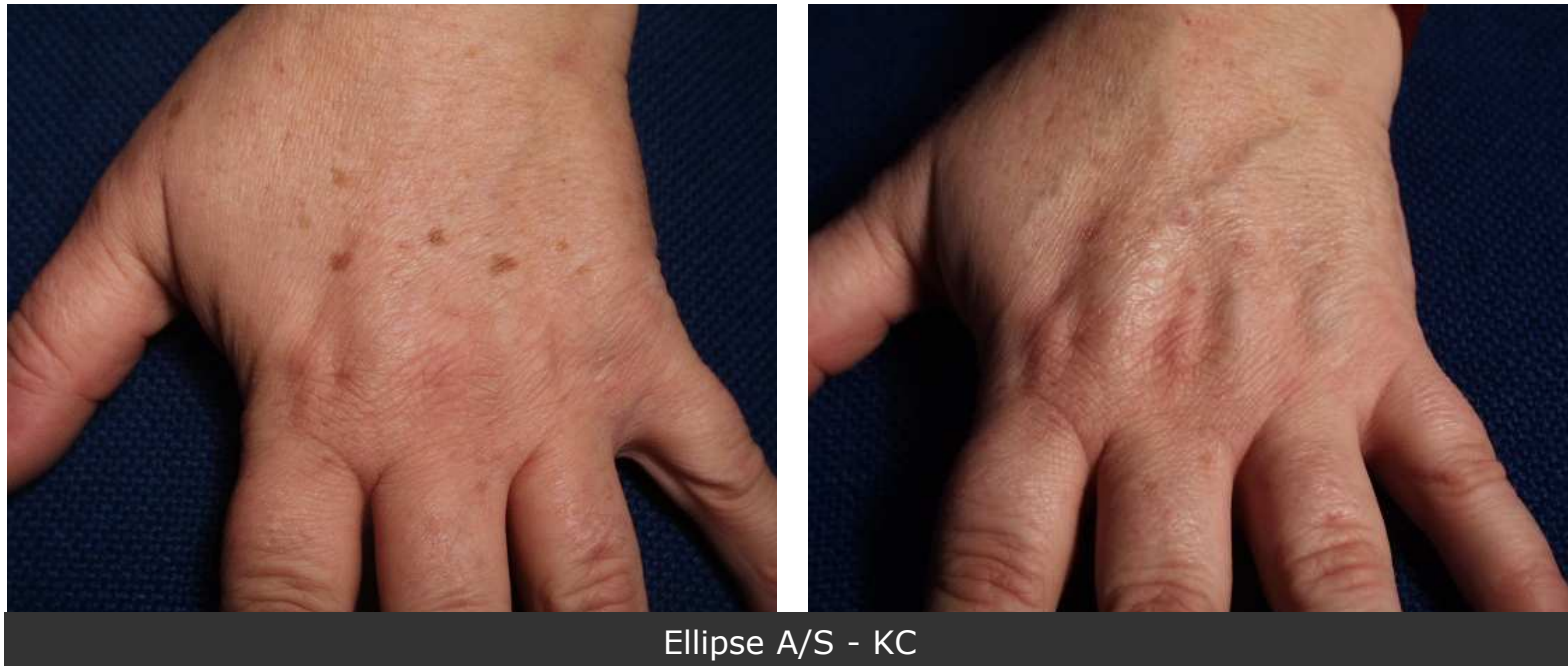

Before and 1 month after 1 treatment

Pigmented Lesions



Solar lentigo



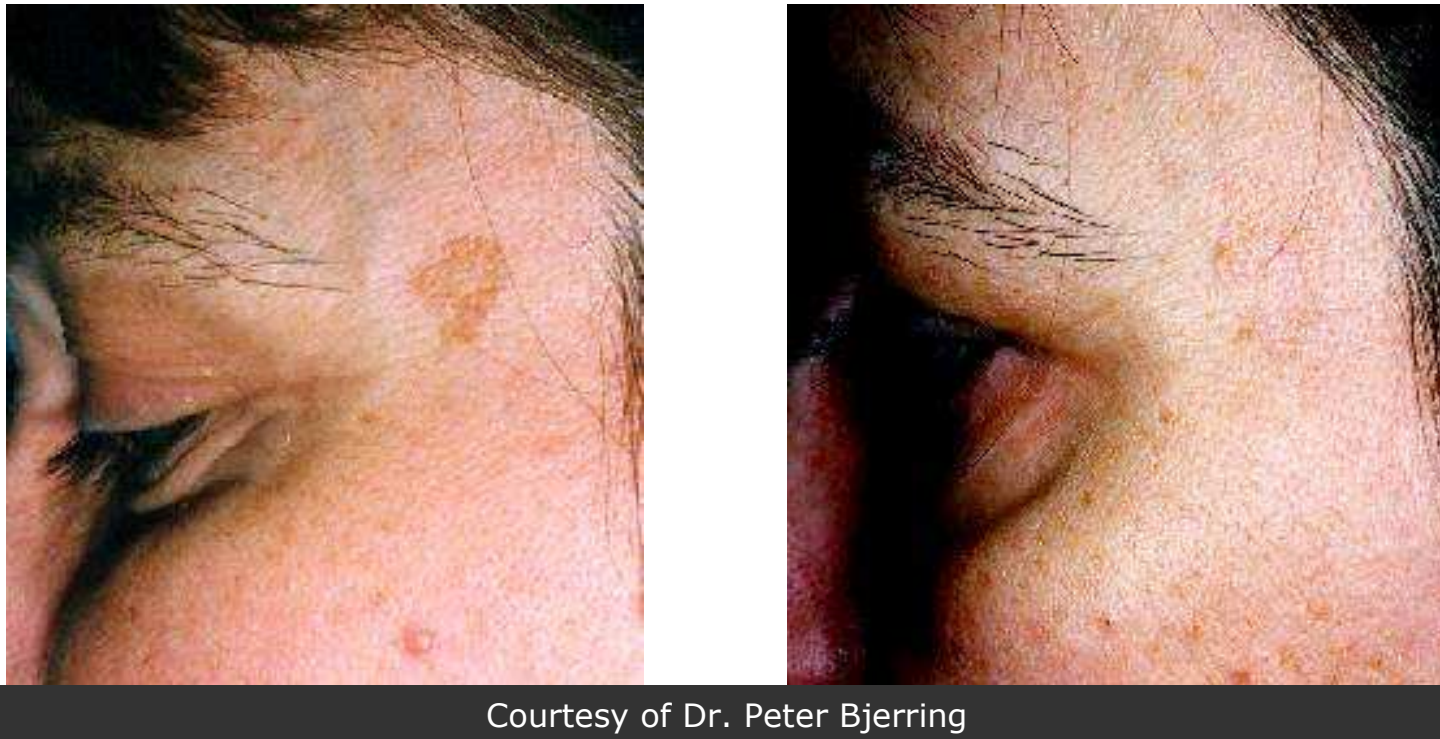

Before and 2 months after 1 treatment

Pigmented Lesions



Solar lentigines



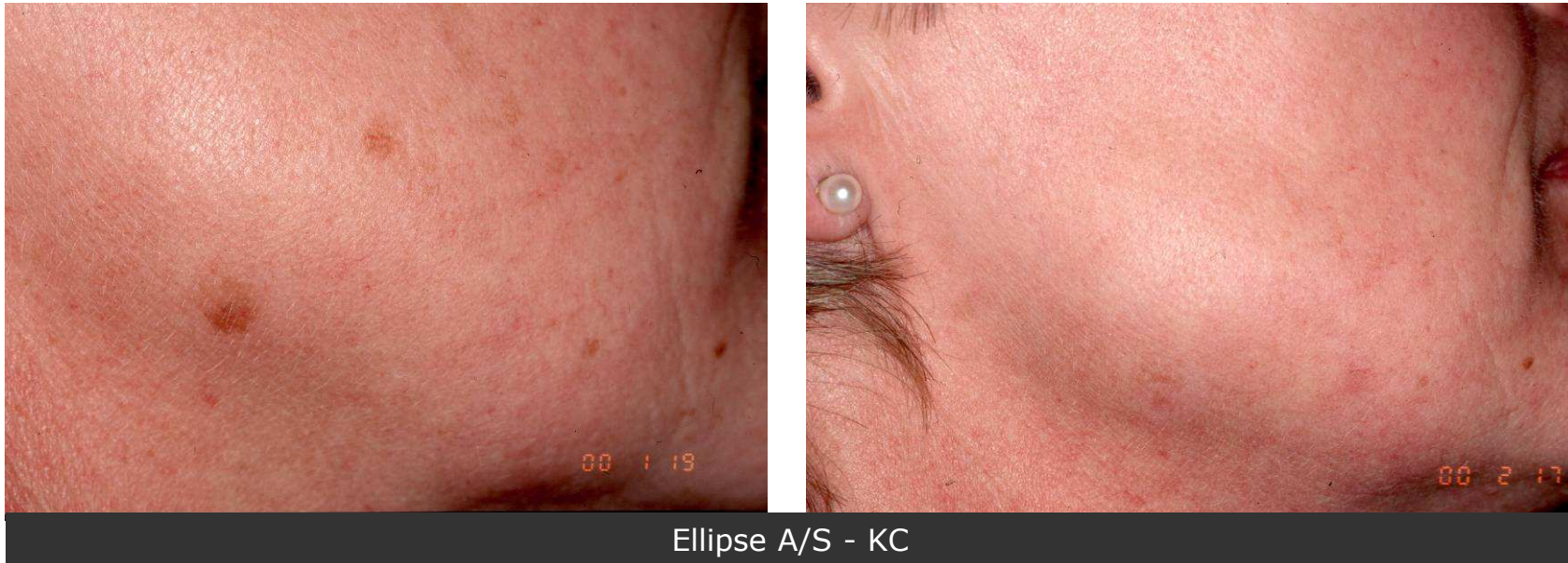

Before and 1 month after 1 treatment

Pigmented Lesions



Solar lentigines



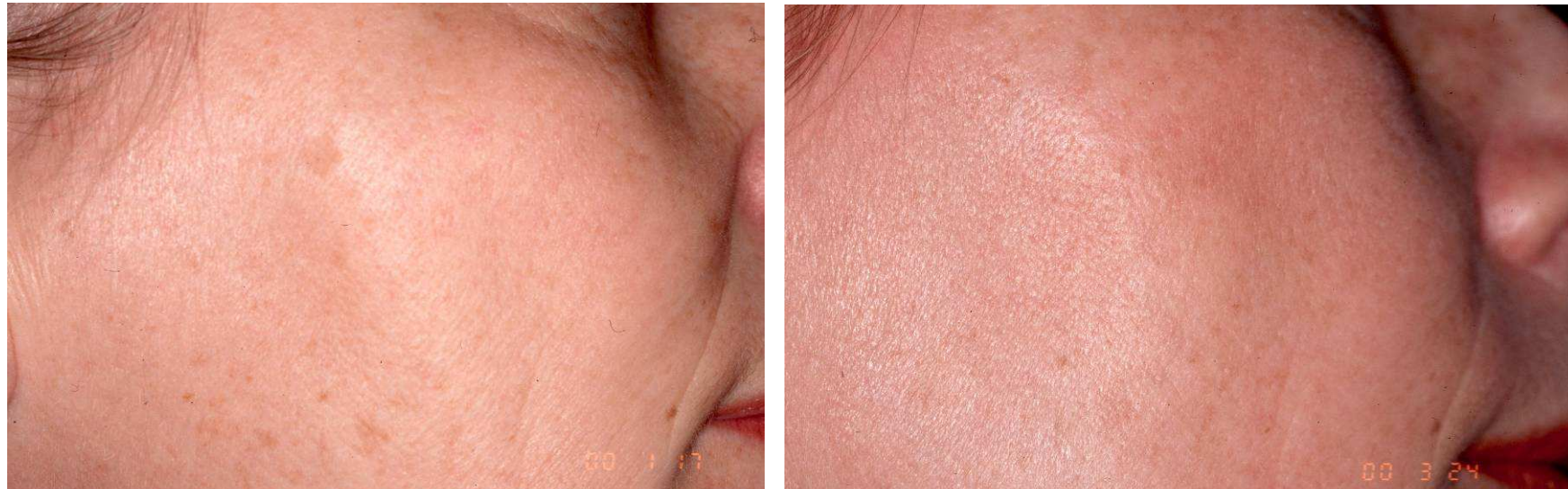

Ellipse A/S - KC

Before and 1 month after 1 treatment